75 year old female C.C : Chest pain (acute, known 3VD) Past medical history : DM (+) HT (+) Smoking (-) dyslipidemia (-) Family Hx (-)

# **EKG at admission**

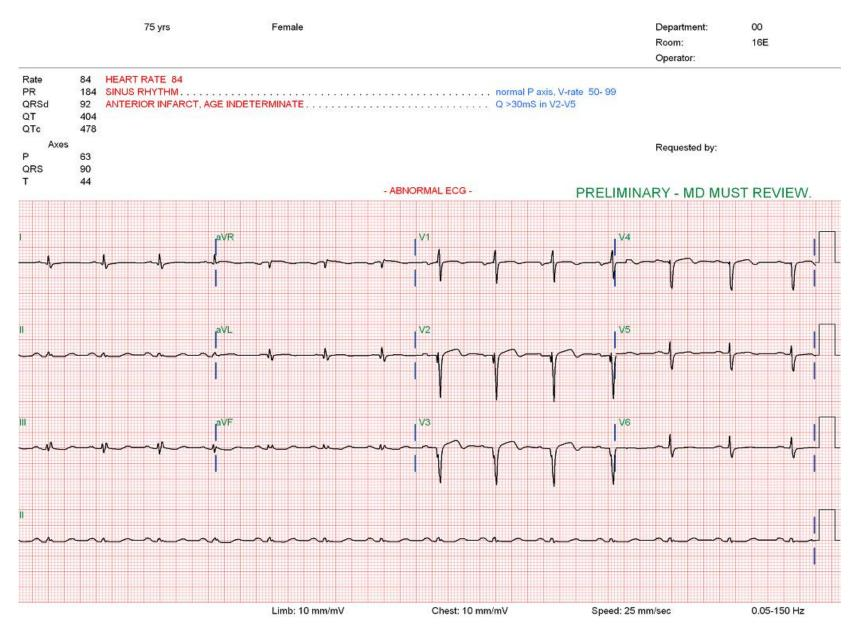

# EchoCG at admission

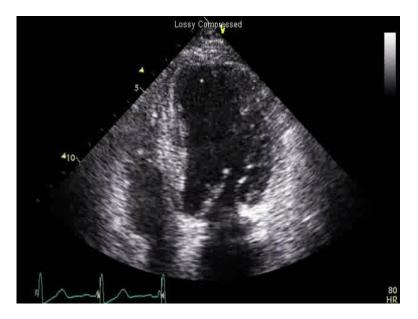

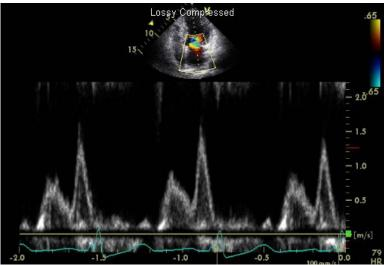

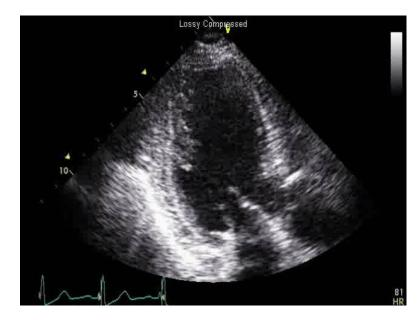

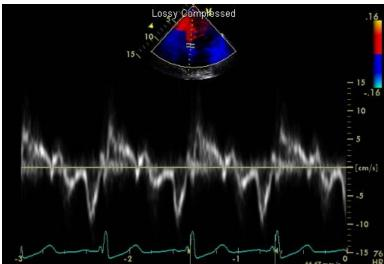

# **Coronary Angiography**

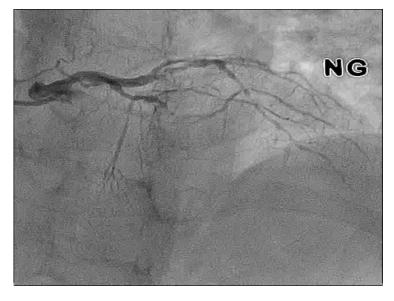

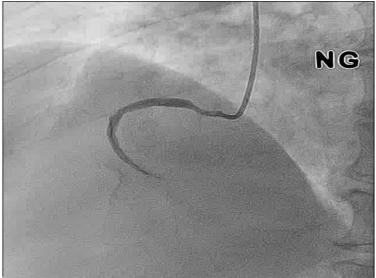

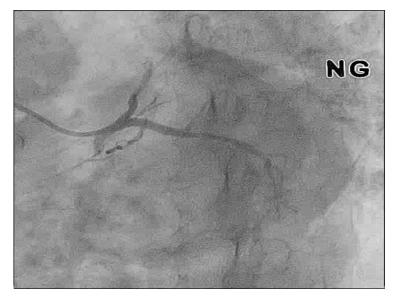

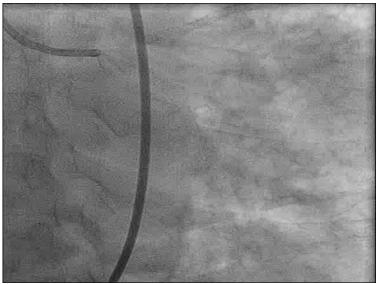

## EchoCG 6months after MI

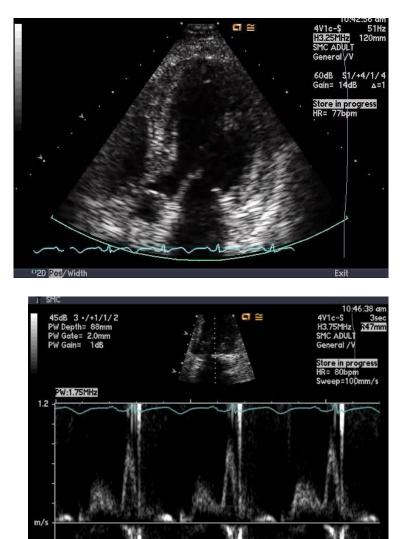

Run/

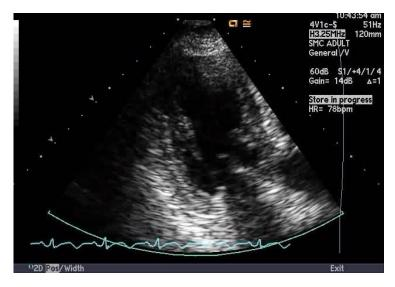

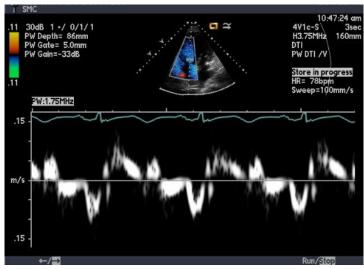

#### DHE (Baseline)

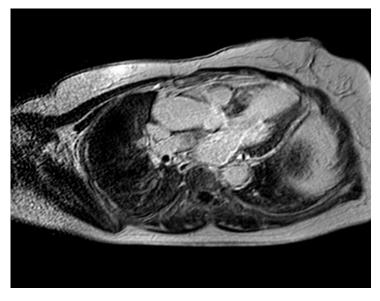

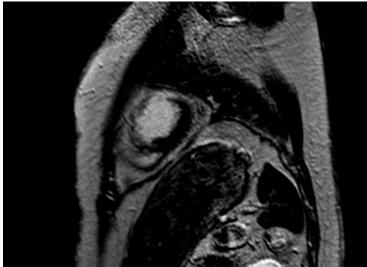

### DHE (6 months later)



