

BRIEF CASE PRESENTATION

91 y.o. patient Male.

Still working as lawyer

Hypertension. Smoke

Severe calcific aortic stenosis. AVA 0.6 cm². PG
106/64 mmHg Mild to moderate aortic regurgitation

EF 65%.

In the last 3 months dyspnea, angina and fatigue



BRIEF CASE PRESENTATION

Comorbidity

Severe Abdominal Aortic Atherosclerotic

Mild renal failure



BRIEF CASE PRESENTATION



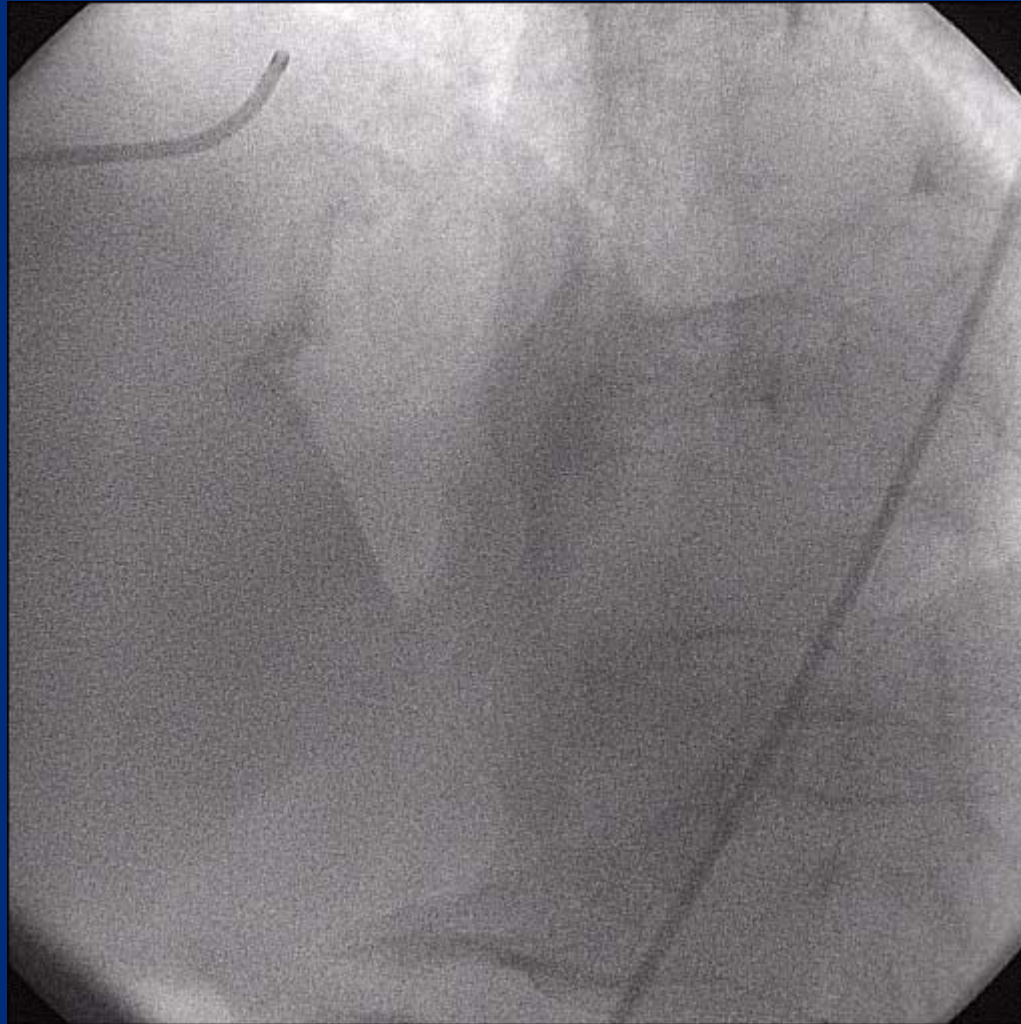

S.C. Cardiologia 2 – A.O. S. Giovanni Battista – Molinette - Torino



BRIEF CASE PRESENTATION



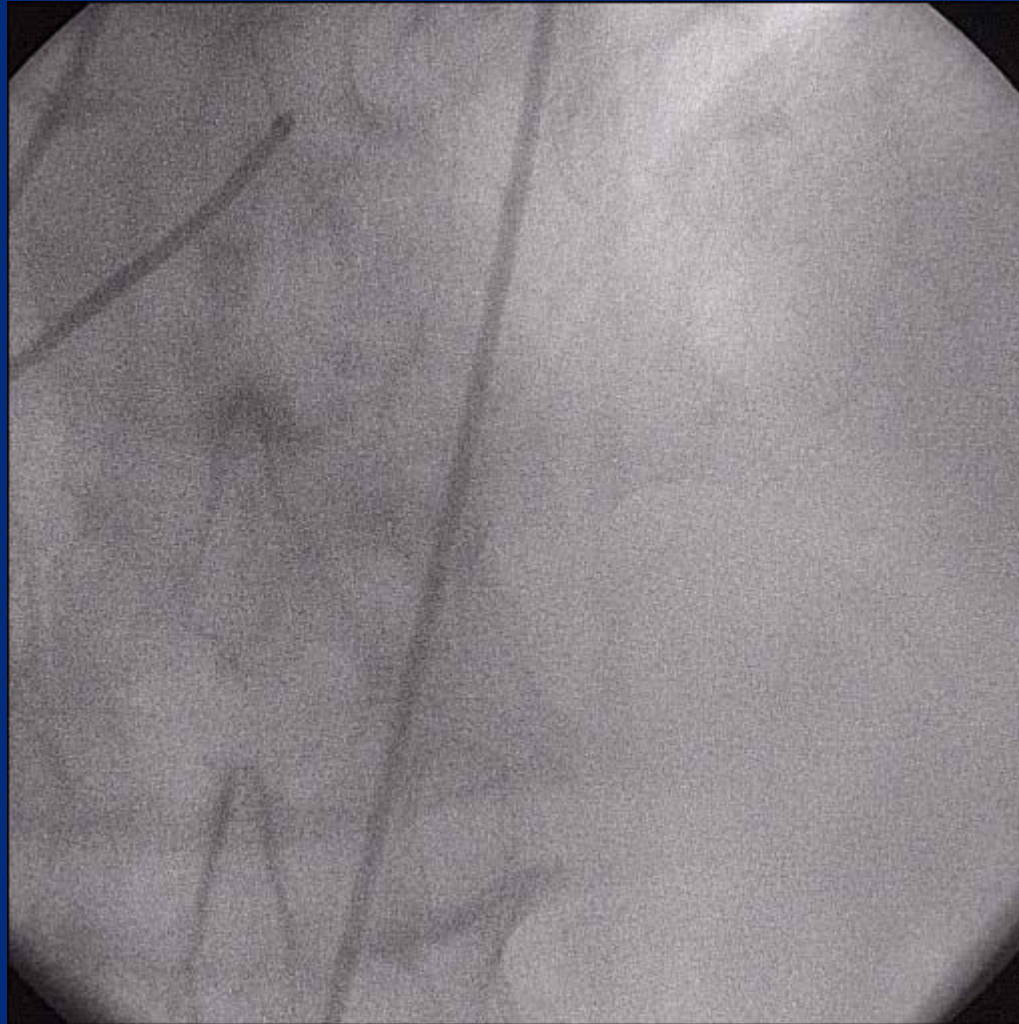

S.C. Cardiologia 2 – A.O. S. Giovanni Battista – Molinette - Torino



BRIEF CASE PRESENTATION



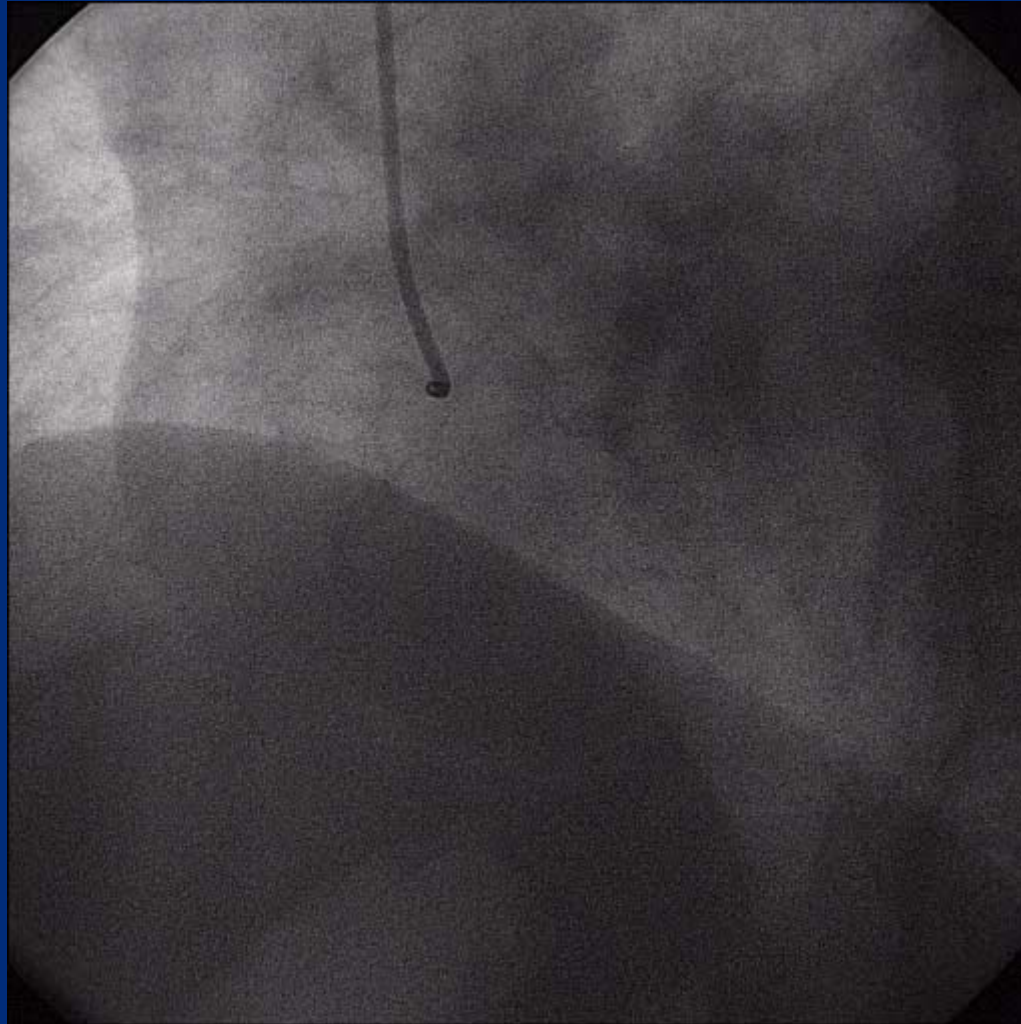

BRIEF CASE PRESENTATION



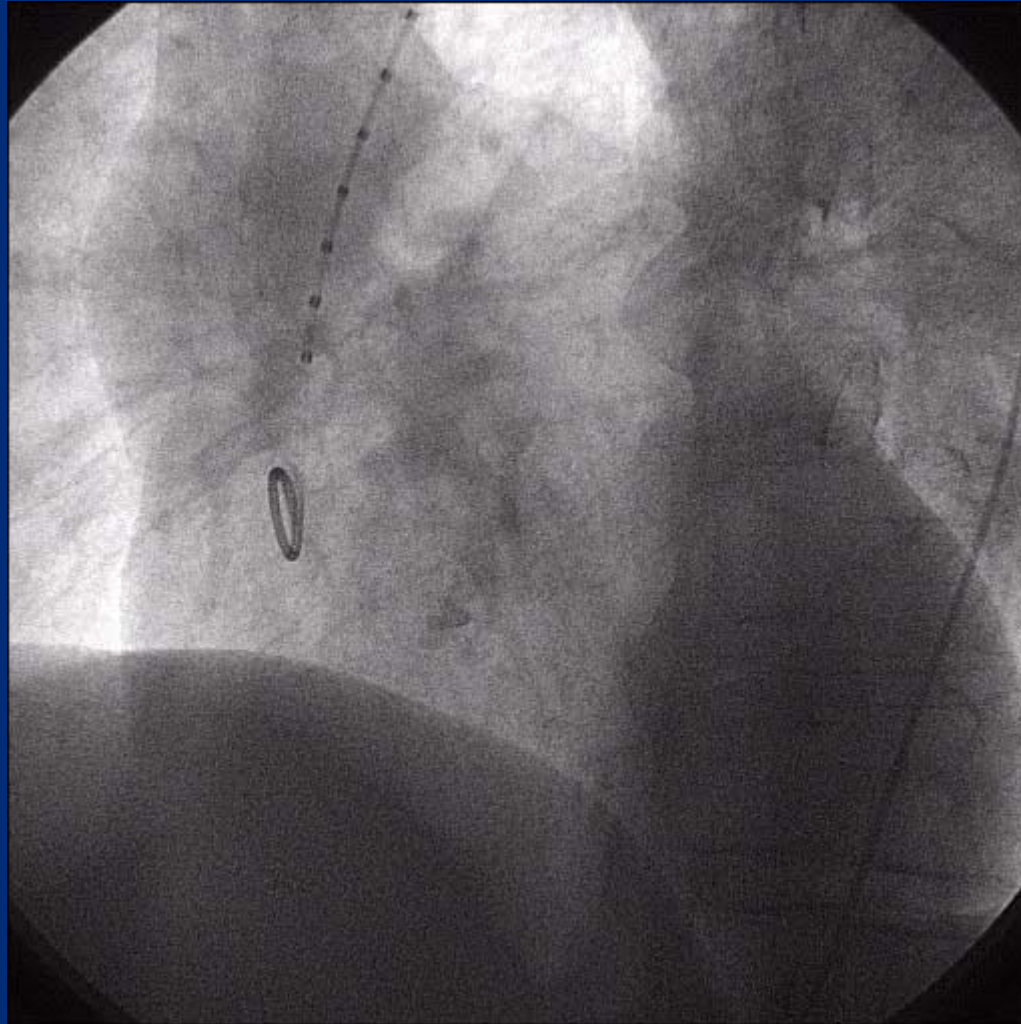

S.C. Cardiologia 2 – A.O. S. Giovanni Battista – Molinette - Torino



BRIEF CASE PRESENTATION



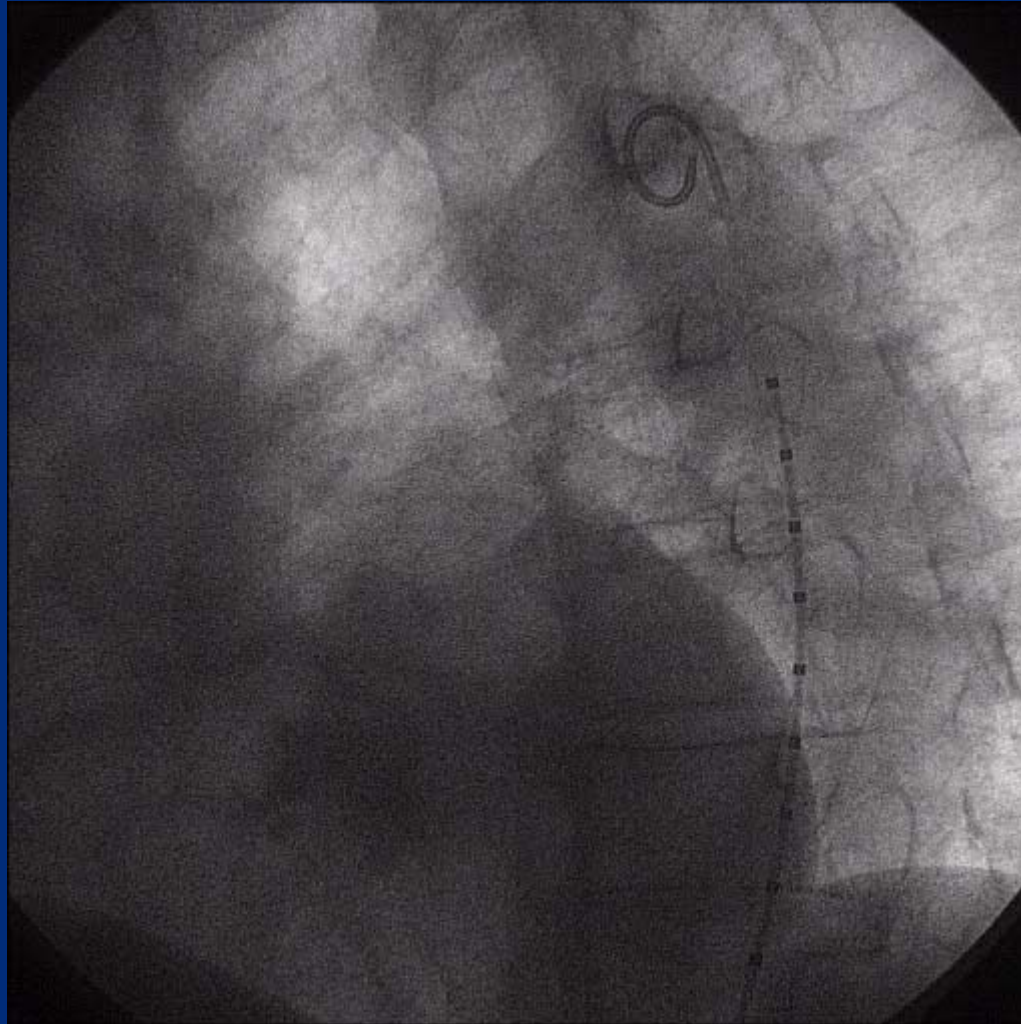

BRIEF CASE PRESENTATION

What would you do?

Surgery valve
replacement

Percutaneous aortic
valve replacement

Transapical aortic
valve replacement

Medical treatment



BRIEF CASE PRESENTATION

Euroscore

Logistic 24.06

Standard 11



BRIEF CASE PRESENTATION

TAVR Procedure



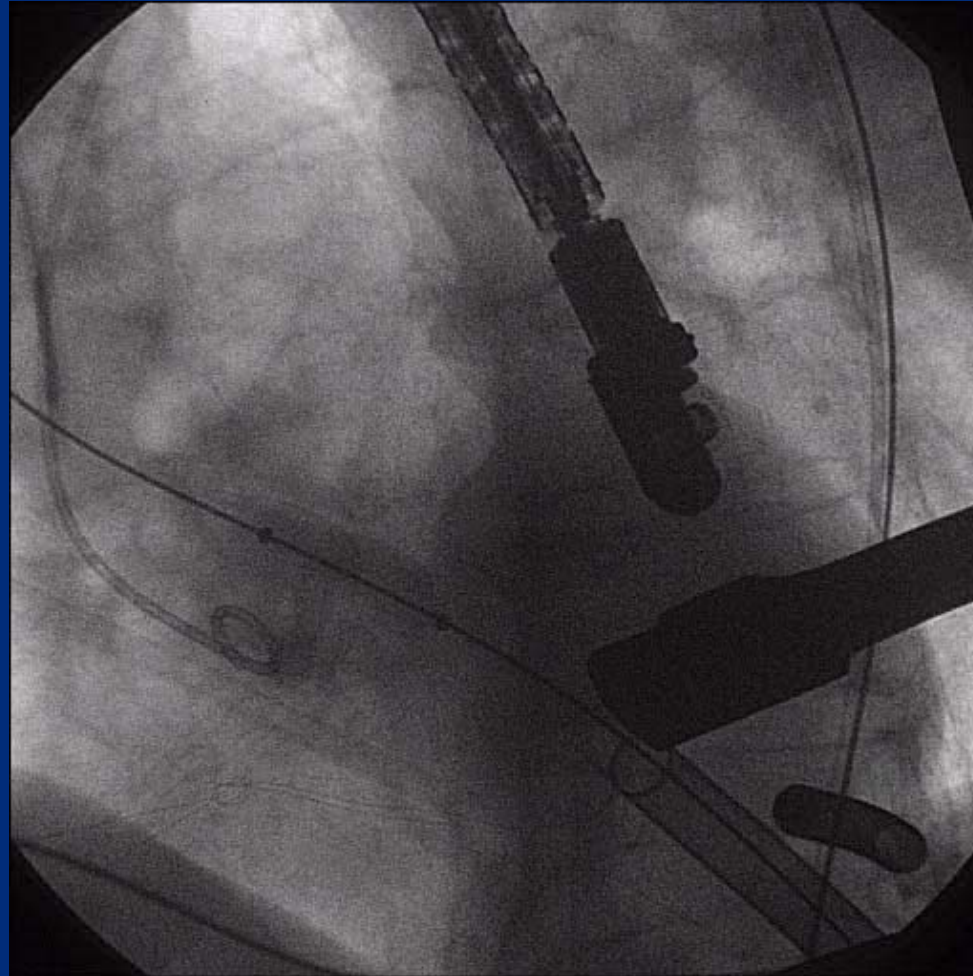

S.C. Cardiologia 2 – A.O. S. Giovanni Battista – Molinette - Torino



BRIEF CASE PRESENTATION



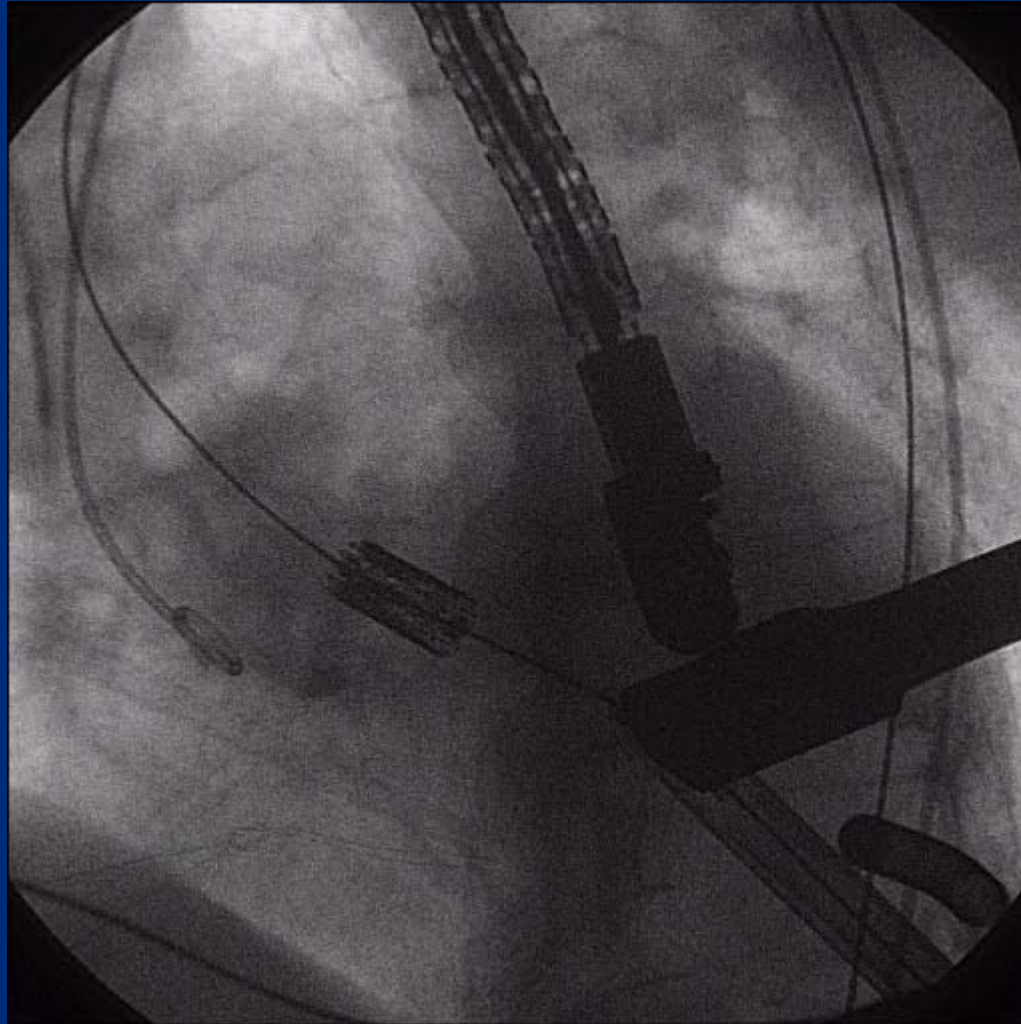

S.C. Cardiologia 2 – A.O. S. Giovanni Battista – Molinette - Torino



BRIEF CASE PRESENTATION



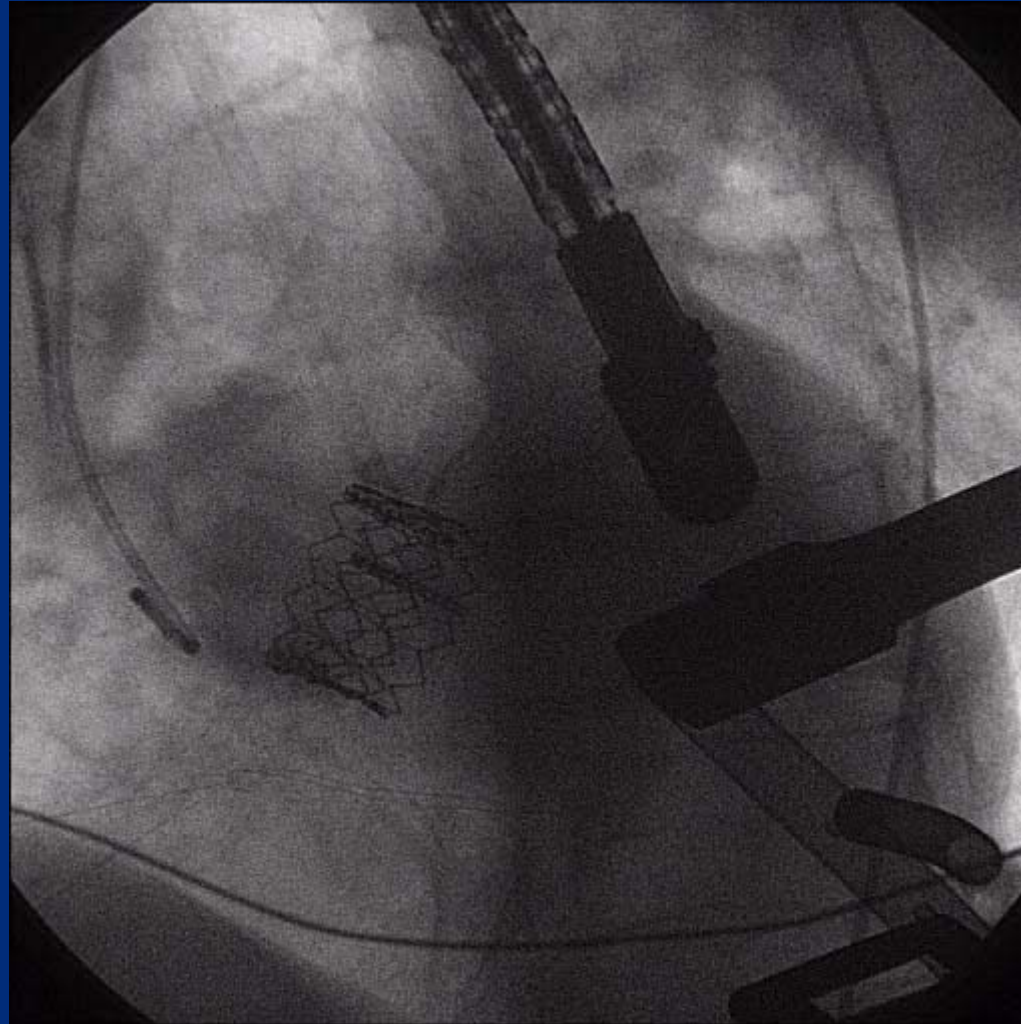

S.C. Cardiologia 2 – A.O. S. Giovanni Battista – Molinette - Torino





BRIEF CASE PRESENTATION

1 day hospitalization in intensive care unit

Fast recovery

Optimal Short-term follow-up

